MUSCLE BIOPSY IN BRIEF

CHOOSE A MILDLY AFFECTED MUSCLE

1 Skeletal muscle biopsied



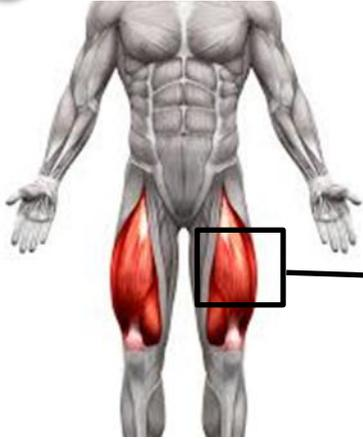

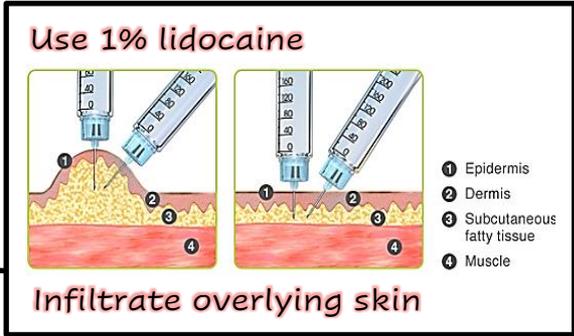

AVOID:
Epinephrine
Cauterization
Infiltrating muscle itself

Muscle is biopsied on the side opposite to that examined by EMG

or any other suitable muscle



4



3



2



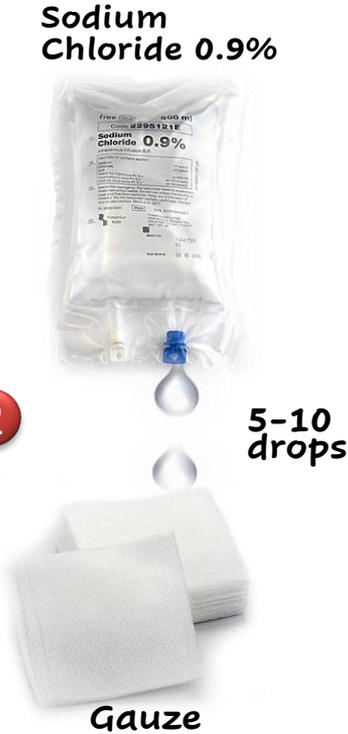

5-10 drops

Gauze

No saline, ice or formalin in the plastic container

Do not stretch, stich or fix the muscle sample